

Figure 2. Cervical AP Film Demonstrating Cervical Emphysema



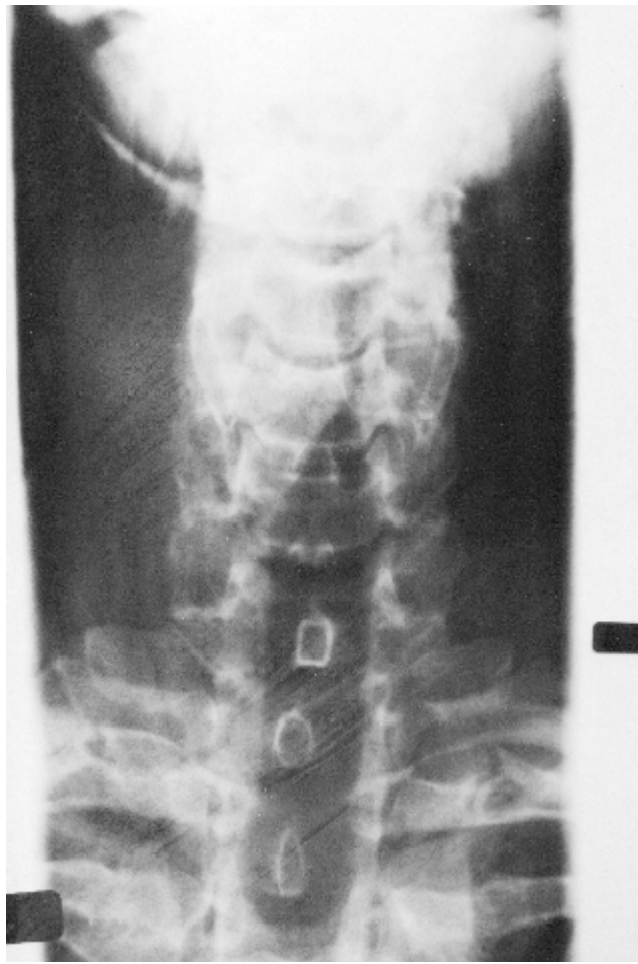

Figure 3. Lateral Cervical Spine Film Demonstrating Cervical Emphysema

